

Forensic Anthropology Skeletal Packet

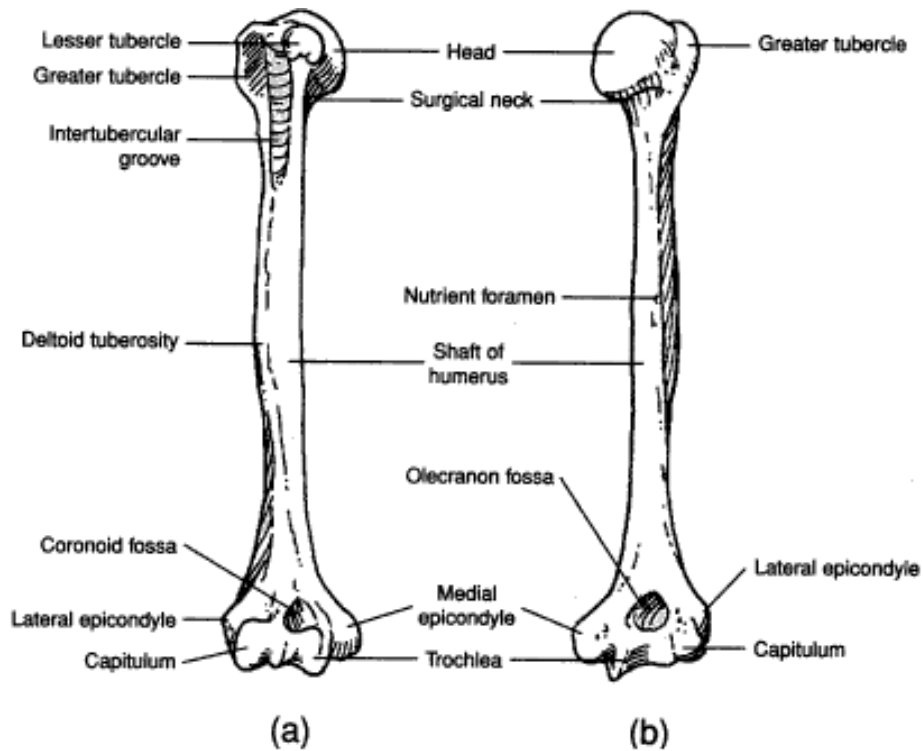

Figure 6-8. The right humerus (a) anterior view and (b) posterior view.

Pelvic





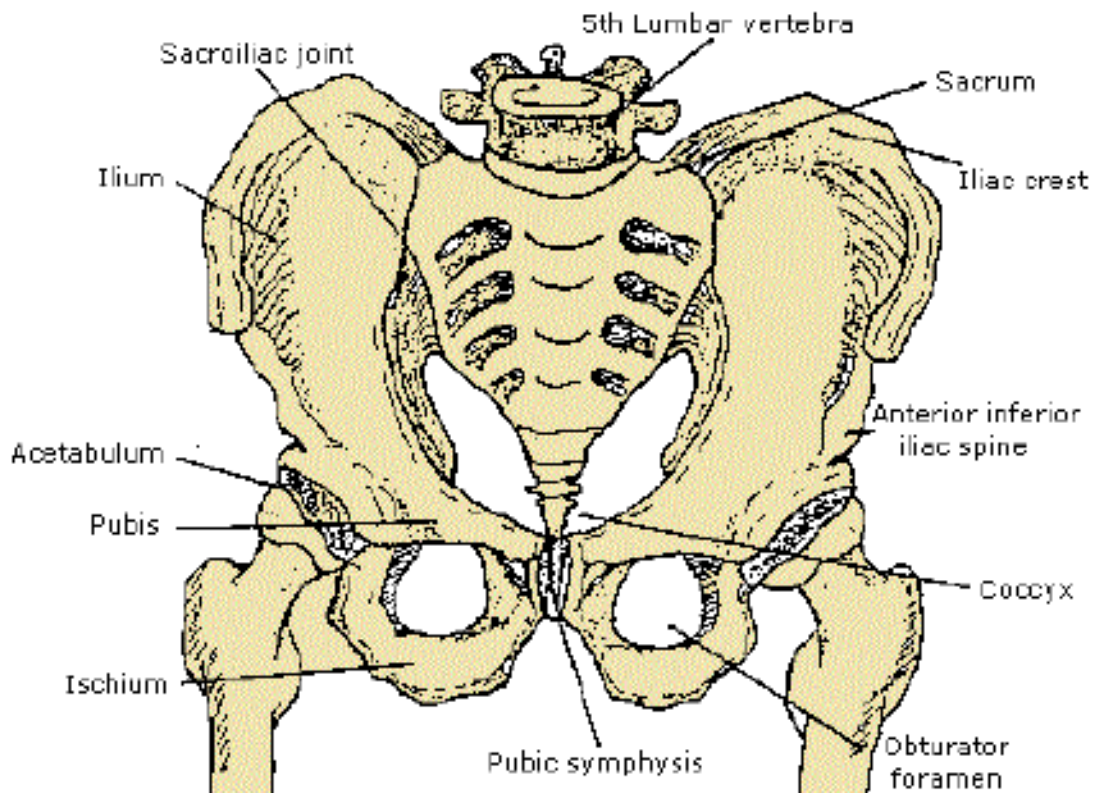

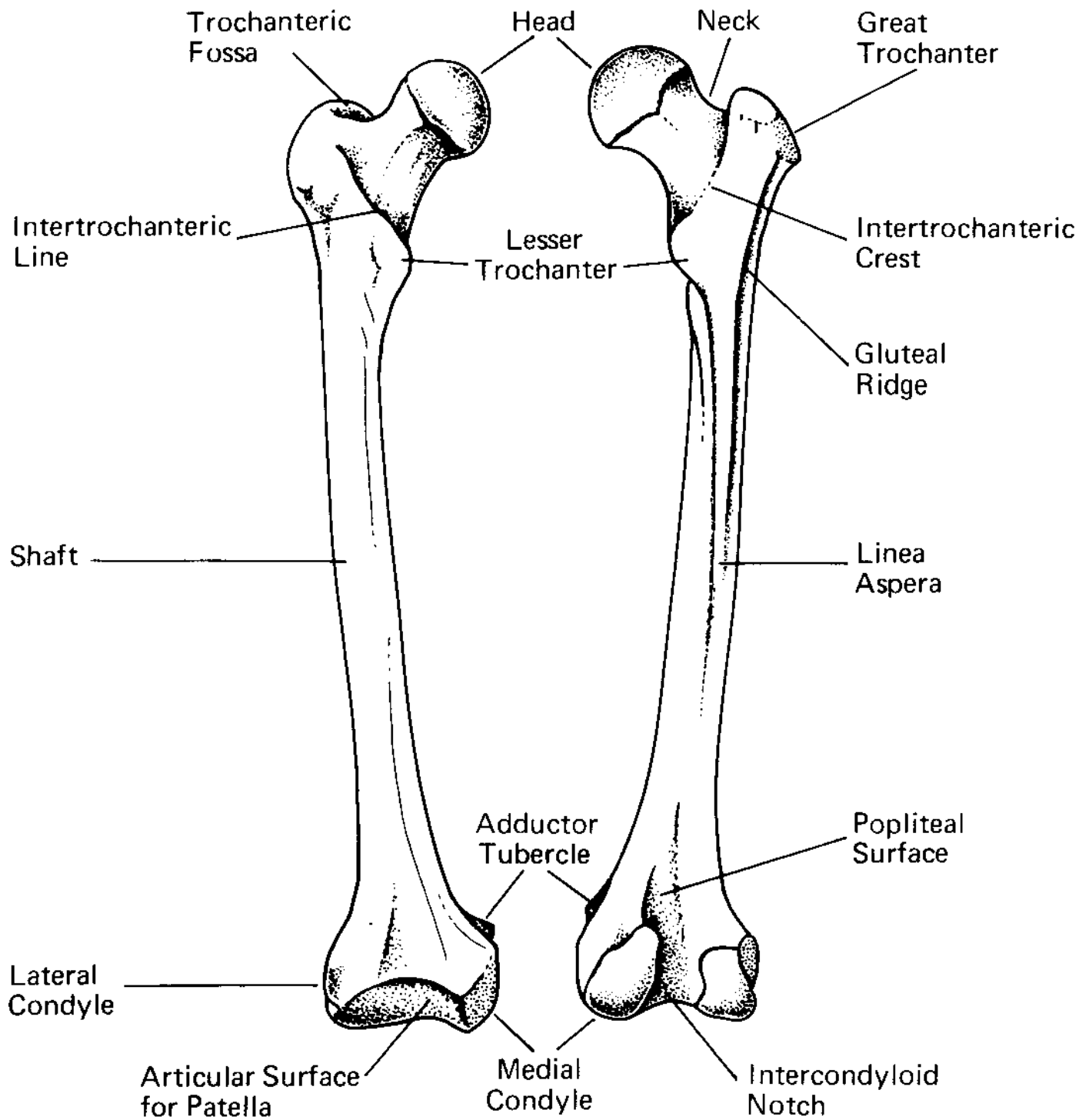

Anterior (*left*) and posterior views of right femur.

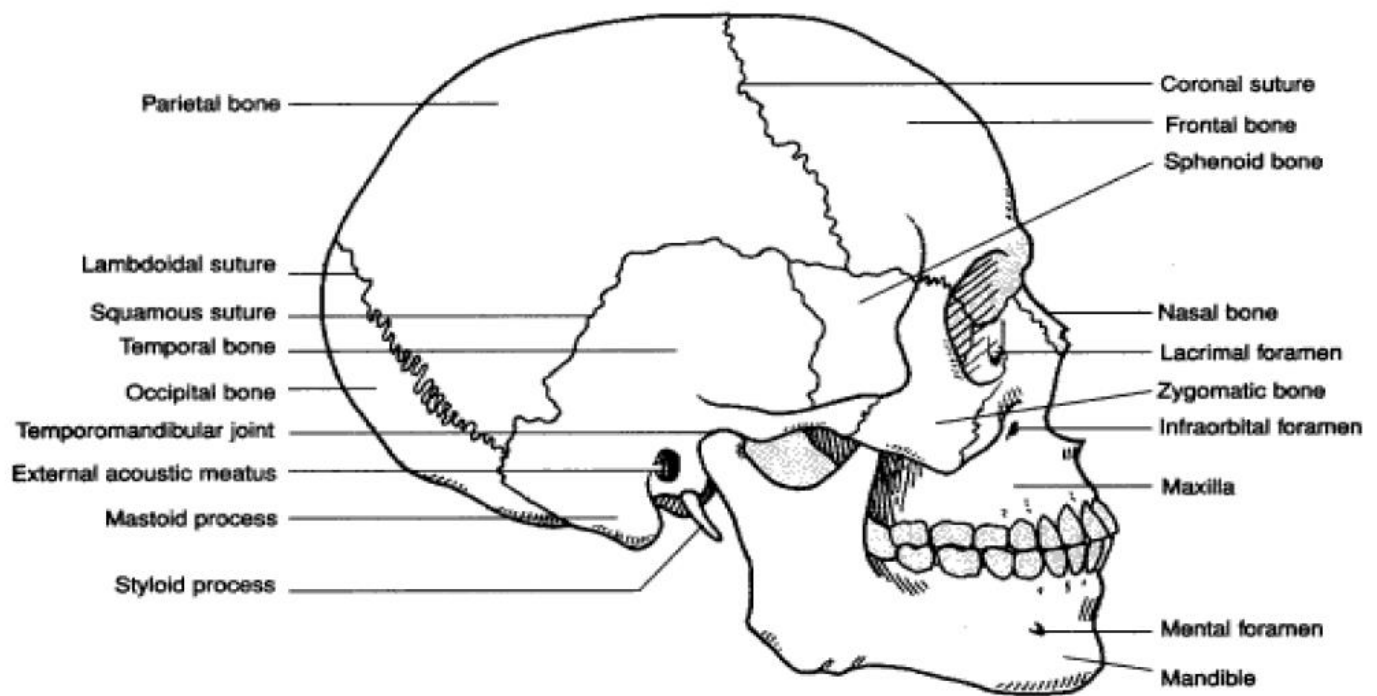

Figure 6-3. A lateral view of the skull.

Skull

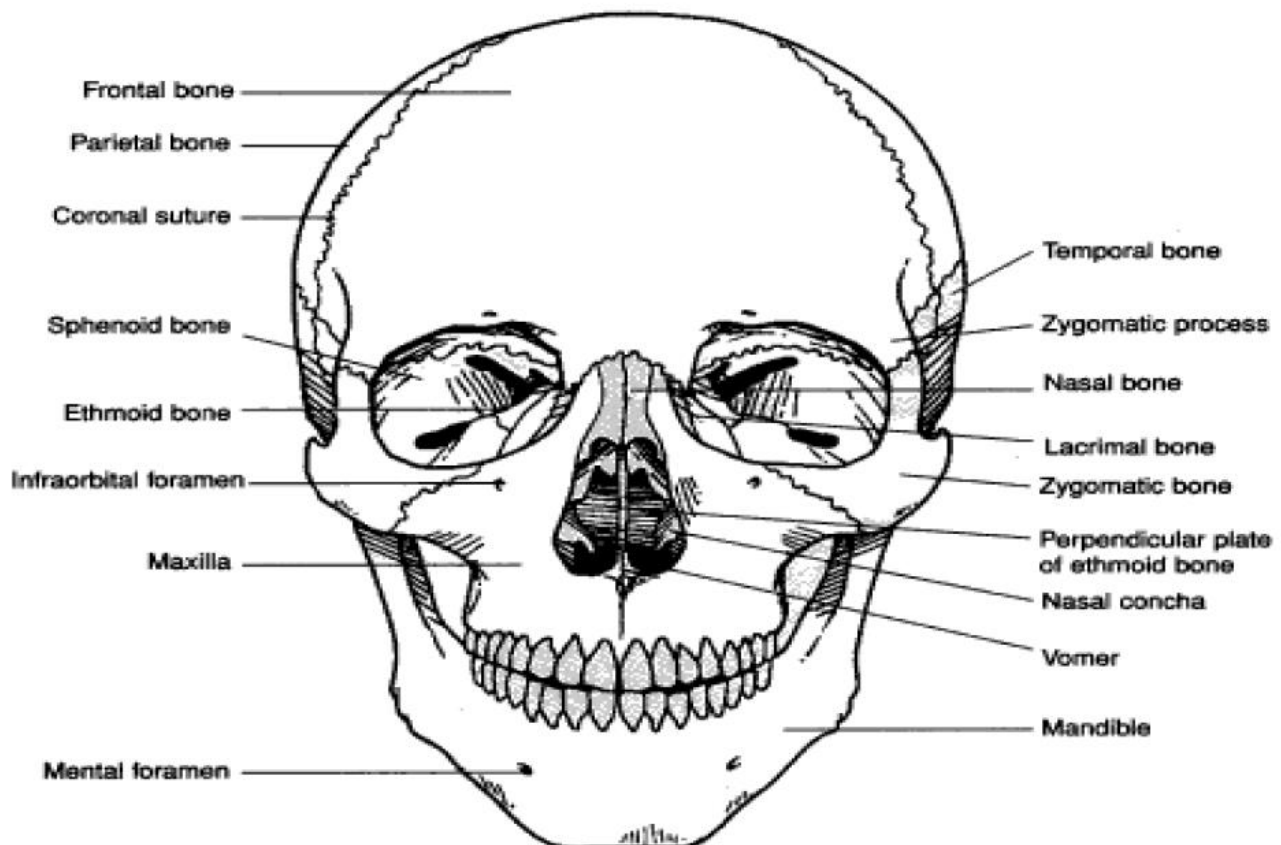

Figure 6-2. An anterior view of the skull.

